

Case by a kind courtesy of Dr. Carmy Michael, Dental Implant Institute of The West Coast. www.diiwc.com

RIDGE SPLIT CLINICAL CASE

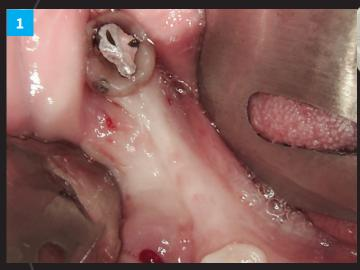

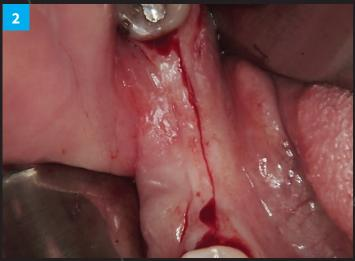

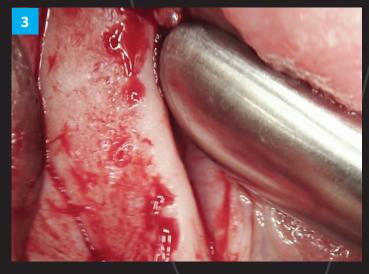



Pre-clinical picture: Thin ridge

- 1. CT preop screenshots show insufficient B/L width.
- 2. If the implants were placed in the centre of the bone like it was, then the restoration would have been too lingual and all sorts of problems would have happened.
- 3. Flap reflection and first cut followed implant positioning.
- 4. Splitting went on gradually.
- 5. DSI Premium Spiral 3.5x10 in the second premolar.
- 6. DSI Premium Spiral 5x10 in the second molar region.
- 7. DSI Premium Spiral Healing abutments 3.8x5 & 5.5x5.
- 8. Zenoss Xenograft placed on the buccal after the release of flap.
- 9. DSI Suturing using PGCL vertical mattress on mesial of PM.
- 10. Suturing using PGA vertical mattress on mesial of PM.
- 11. Deep horizontal suture and locking continuous mattress in between implants to achieve closure.
- 12. Area irrigated with Tetracycline solution throughout the surgery.
- 13. Digital scan for restoration in 4 months.

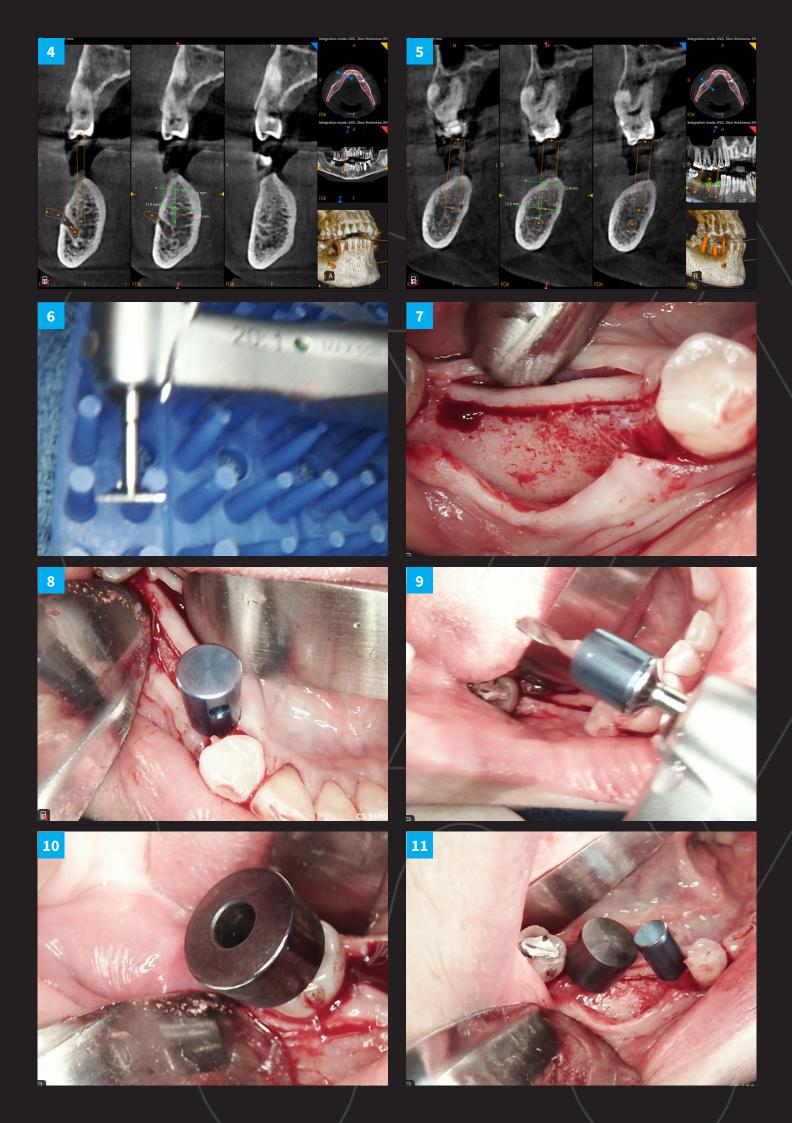

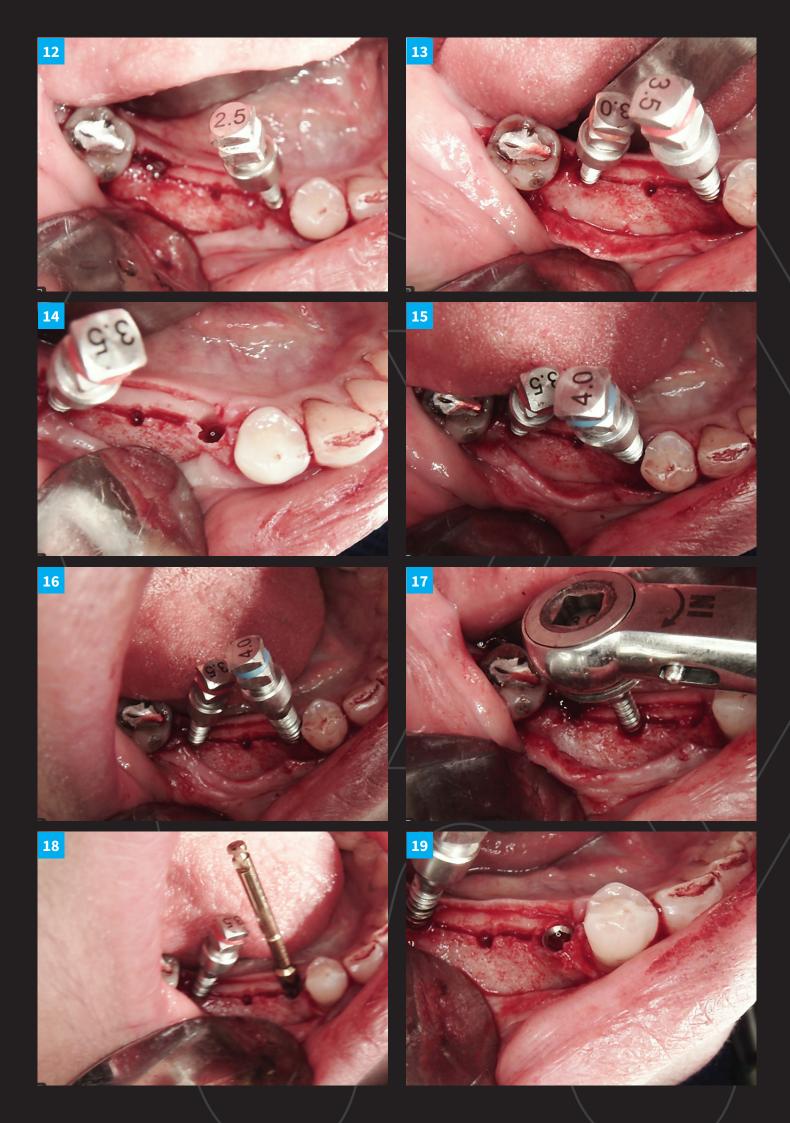

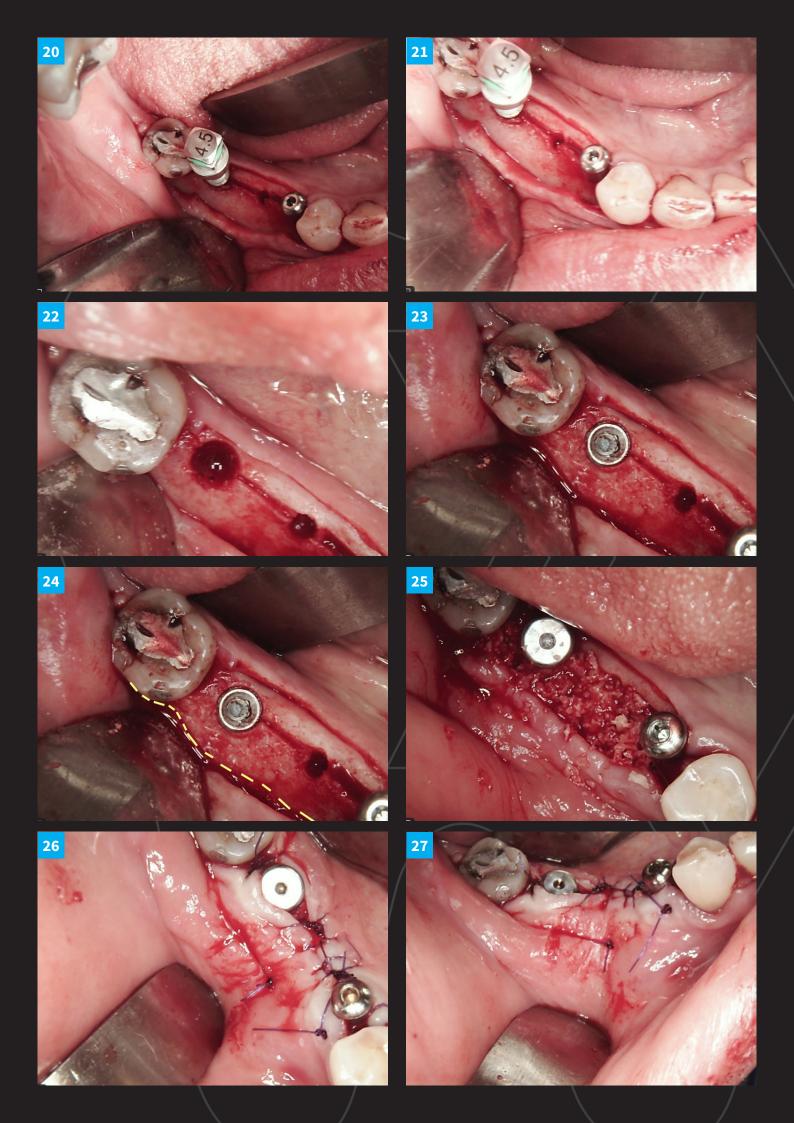

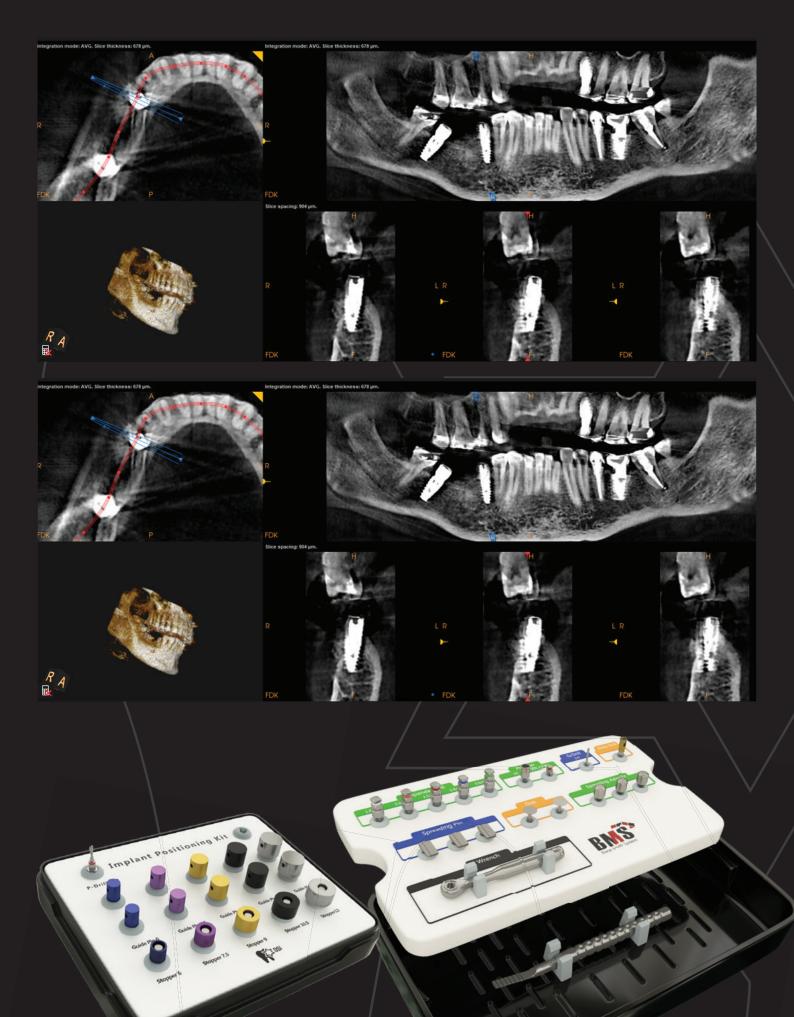

Ref: SD-IPO Ref: SD-BMS

Case by a kind courtesy of Dr. Carmy Michael, Dental Implant Institute of The West Coast. www.diiwc.com

- We will establish a true mentee-mentor partnership with specific goals to be accomplished throughout the course of the mentoring program.
- Many offices have greatly benefited from mutual cooperation.
- We've been there, Done that and now we are passing what we have to our partners, Successes, Failures, Advances, Changes and Pearls.
- · Come join us in the wonderful world of dental implantology.
- Treat yourself and your staff to a truly priceless journey.

https://www.diiwc.com/courses







